EFFECT OF ALPINIA OFFICINARUM AQUEOUS EXTRACT ON LIPOPOLYSACCHARIDE - INDUCED ACUTE LUNG INJURY IN RATS

By

Shaimaa H Negm Home Economic Department, Specific Education Faculty, Port Said University, Egypt Shaimaa a negm@yahoo.com Shaimaa.a.negm@gmail.com Hany Gaber El-Masry Nutrition and Food Science Department, Faculty of Home Economics, Helwan University

Alaa O Aboraya Nutrition and Food Science Department, Faculty of Home Economics, Helwan University

Research Journal Specific Education

Faculty of Specific Education Mansoura University

ISSUE NO. 78 OCTOBER , 2023

— Effect of Alpinia officinarum Aqueous Extract on Lipopolysaccharide - Induced Acute Lung Injury

EFFECT OF ALPINIA OFFICINARUM AQUEOUS EXTRACT ON LIPOPOLYSACCHARIDE - INDUCED ACUTE LUNG INJURY IN RATS

Shaimaa H Negm* Hany Gaber El-Masry^{**} Alaa O Aboraya^{**}

Abstract:

The objective of this study was to assess the effect of Alpinia officinarum aqueous extract (AOAex) on Lipopolysaccharide (LPS)induced ALI. 50 adult albino male rats Sprague-Dawley strain weighting (180±10 g) were divided randomly into two groups: First main group 9 rats received a baseline diet served as negative control group. Second main group 41 rats, LPS were injected at a dose of 50 mg/kg into the rats to cause ALI, after that 5 rats from LPS groups were slaughtered to confirm ALI. Then, rats reclassified into 4 equal groups (9 rats each) as following: Group 1 served as the control positive group and 3 treated rat groups were fed basal diets and given oral doses of AOAex (100, 150, and 200 mg/kg) for 28 day. The results revealed that in the all rat groups treated by different levels of AOAex, pro-inflammatory cytokines (IL-1 β , IL-6, IL-10, TNF- α) and oxidative stress decreased. Also, neutrophil infiltration, lymphocytes, monocytes and IgE level reduced. Correspondingly, hematological parameters (Hb, HCT, RBCs, WBCs) and antioxidant enzymes (SOD, CAT, GSH and GPX) were improved dramatically in serum, lung tissues and bronchoalveolar lavage fluid. Additionally, there were significant improvements in the histological examination of ALI brought on by LPS. It can be recommend that the consumption of Alpinia officinarum aqueous extract (AOAex) have antioxidant and anti-inflammatory effects and that play significant safer role from treatment of acute lung injury and inhibit of inflammatory and complications in rats.

Keywords: Alpinia officinarum, acute respiratory distress syndrome, pulmonary fibrosis, proinflammatory cytokines, lipopolysaccharide, rats.

^{*} Home Economic Department, Specific Education Faculty, Port Said University, Egypt ^{**}Nutrition and Food Science Department, Faculty of Home Economics, Helwan University

Introduction

Acute lung injury (ALI) is a serious condition with a multifactorial pathophysiology that is primarily characterised by dysregulation of the inflammatory response, disruption of the pulmonary endothelium and epithelial barriers (**Cen et al., 2021**). Globally, ALI is a life-threatening disease and a complex disease that is closely correlated with inflammatory processes and immunological responses (**Karki et al., 2021**).

Lipopolysaccharide (LPS) is the primary contributor to Gramnegative bacterial infections which appear to be the main cause of ALI, which happens 4-48 h after pathogen exposure (**Gabarin** *et al.*, 2021). LPS are also known as endotoxins and it is a critical component of the bacterial outer membrane that can cause acute lung injury by overproducing numerous pro-inflammatory cytokines and accelerating cell infiltration in lung tissues. This is accompanied by acute hypoxic respiratory insufficiency, interstitial or alveolar oedema, and diffuse pulmonary edoema (Li *et al.*, 2021). As a result, novel treatments that are very effective and safe are required to improve ALI, such as the use of natural plants.

Alpinia officinarum Hance (A. officinarum) lesser galangal is a crucial member of the Zingiberaceae family (Saboo et al., 2014). Galangal rhizome resembles ginger in appearance and flavour and grows in Asian countries (Akbar, 2020). The rhizomes of A. officinarum are widely used as a food ingredient and herbal medicine. It has been used in drinks, flavours, spices, drinks (Lim, 2016). A. officinarum represent an invaluable natural source of many bioactive components. It is known to exhibit a beneficial effect for anti-inflammatory and anti-oxidant (Yoo et al., 2021). A. officinarum extract was an effective treatment for particulate matter-induced lung injury in mice, through reversing cell membrane damage, decreasing oxidative stress, and inflammation (Zhao et al., 2019). The common cold, bronchial catarrh, throat infections, viral disorders, inflammation , microbial infection are just a few of the conditions that the rhizome is frequently used to treat (Jantan et al., 2023). Therefore, this study was carried out to

evaluate the possible effects of *Alpinia officinarum* aqueous extract on against acute lung injury in rats by lipopolysaccharide.

Material and method

Material

- **Chemicals**: Basal diet, Casein, cellulose, vitamins and minerals were purchased from the General Company for Commerce and Chemicals, Cairo, Egypt.
- **Kits** for determination of all hematological, antioxidant parameters, Lipopolysaccharide (LPS) (*Escherichia coli*) and cytokines from enzyme-linked immunosorbent assay (ELISA) were purchased from Sigma-Aldrich for use in analysis.
- **Plant**: Rhizomes of *A. officinarum* were purchased from a market for herbs in Port Said, Egypt.
- Animals: 50 Sprague-Dawley albino rats weighing (180±10g) were purchased from the National Organisation for Drug and Control Research in Giza, Egypt.

Method

Preparation of *A. officinarum* **Aqueous extract (AOAex):** Fresh rhizomes were rinsed under the tap to remove the soil and debris. The rhizomes were subsequently cut into slices, baked in an oven at 40 °C, and ground for 10 min to create a fine powder. Dried *A. officinarum* (1 kg) was extracted in 10 L (1/10, w/v) (g/mL) of distilled water under circumfluence for 3h at 100 \pm 2 °C and its filtration (53 µm mesh) to constitute 100, 150 and 200 mg/kg doses of AO then its kept at -20 °C until further use (**Song** *et al.*, **2021**).

Chemical analysis

A. officinarum was examined using conventional techniques for moisture, protein, fat, ash, and crude fibre according to **AOAC**, (2010). By using the differential, total carbohydrates were computed.

Total phenolic content (TPC)

The Folin-Ciocalteu technique was used to determine the TPC using common gallic acid (**El-shiekh** *et al.*, **2019**).

— Effect of Alpinia officinarum Aqueous Extract on Lipopolysaccharide - Induced Acute Lung Injury —

Total flavonoids content (TFC)

The total flavonoid content was found utilising a conventional quercetin aluminium chloride colorimetric technique (Chatatikun and Chiabchalard, 2013).

Determination of DPPH radical scavenging activity

Methanol solution of DPPH was used as a reagent for the spectrophotometric assay with slightly modifications (**Mensor** *et al.*, 2001). Percent inhibition was calculated using the following expression (**Singh** *et al.*, 2008).

% Inhibition = $(\mathbf{A}_{blank} - \mathbf{A}_{sample} / \mathbf{A}_{blank}) \times 100$

Biological Experiment

50 male rats (180 ± 10 g bw) were fed on a basal diet for 7 days. According to **Reeves** *et al.*, (**1993**), the basal diet (AIN-93M) was created to provide rats with the suggested amounts of nutrients.

Ethical approval: The study received approval from the research ethics committee of the nursing faculty of Port Said University, code number: NUR (7-5-2023) (25).

After acclimatization, rats were randomly divided into two groups: First main group 9 rats received a baseline diet served as negative control group. Second main group 41 rats, Lipopolysaccharide (LPS) was injected at a dose of 50 mg/kg to cause ALI according to **Lee** *et al.*, (2019). Plasma and lung tissues were collected for the purpose of analyzing inflammatory cytokines 24 h after the LPS injection, 5 rats from LPS groups were slaughtered to confirm ALI. Then, rats reclassified into 4 equal groups (9 rats each) as following: Group 1 was supplied only the basal diet as (LPS) rats positive control, and the three other groups were fed standard diets and given oral doses of AOAex (100, 150, and 200 mg/kg), respectively for 28 day.

After the experiment was completed, blood samples from the orbital plexus were collected and centrifuged at 3000 rpm to extract the sera, which were then stored in a deep freezer at -80°C until they were analyses.

Biological Evaluation

The amount of food intake (FI) was recorded daily, while rat's weight was measured once a week to identify body weight gain. Body weight gain (BWG%) and feed efficiency ratio (FER) calculate according to **Chapman** *et al.*, (1959) using the following equation:

 $BWG\% = \frac{Final body weight - Initial body weight}{Initial body weight} \times 100$ $FER = \frac{weight Gain (g)}{Feed intake (g)}$

Collection of Bronchoalveolar Lavage Fluid (BALF)

Rats were euthanized and their thoraxes were opened. Then, a cannula was placed into the trachea, and the right lung lobe was rinsed five times with 1 mL of saline each time. The obtained (BALF) was centrifuged for 10 minutes at 4°C at 2500 rpm to separate supernatants (**Dikmen** *et al.*, **2021**). Protein analysis in the acquired supernatants was performed using the bicinchoninic acid (BCA) test (**Redinbaugh and Turley, 1986**). The counts of neutrophils, lymphocytes, and monocytes were performed in accordance with the literature (**Saadat** *et al.*, **2019**).

Measurement of lung water content

After the rats were anaesthetized, the right lung lobes were extracted and weighed to determine moist weight. The same tissues were then placed in an incubator at 60°C for 72 h and their dry weights were determined. The lung wet-to-dry (W/D) weight ratio was calculated according to **Su** *et al.*,(2023) the following formula.

wet lung weight dry lung weight

Lung water content = _____ X 100

wet lung weight

Biochemical analysis:

Haemoglobin (Hb) and Hematocrite (Hct) were measured depending on the method of **Bain** *et al.*, (2016). Red blood cells (RBCs) and white blood cells (WBCs) were measured depending on the method of **Fischbach**,

For assessing lipid peroxidation, the plasma (2015). level of Malondialdehyde (MDA) was determined according to Draper and Hadley, (1990). Superoxide dismutase (SOD) activity was assessed according to Spitz and Oberley, (1989). Catalase (CAT) was measured by Aebi, (1984), serum glutathione (GSH) levels and Glutathione peroxidase (GP_x) were measured methods by Habig et al., (1974) and Moin, (1986) respectively. The ELISA kit (Bioassay Technology Laboratory (BT Lab)) was used to measure serum cytokines such as interleukin (IL-1β, IL-6, IL-10) and tumor necrotic factor- α (TNF- α) levels in tissue, serum, and BALF according to **Dikmen** et al., (2021).Serum immunoglobulin E (IgE) levels were measured according to Kim et al., (2002).

Histopathological analysis

The lung tissue was perforated with and fixed in formalin solution and embedded in paraffin. Hematoxylin and eosin (H&E)-stained lung slices (4m thick) were seen under a microscope (Leica Microsystems, Germany) at 100X and 200X magnifications (**Nagaraju** *et al.*, **2022**).

Statistical analysis

Results were provided as mean \pm Standard Error (SE). The SPSS programme was used to statistically analyse the data using one-way ANOVA and post hoc multiple comparisons (**Snedecor and Cochron**, **1989**).

Results and Discussion

Table (1) displayed the chemical composition *A. officinarum* powder which found AO had higher content of carbohydrate, crude fiber and moisture (59.94, 17.27 and 11.76) respectively. However, moderate amounts of crude protein lower in fat and ash were observed (5.56, 2.23 and 3.24) respectively. These results agreement with **Negm and Ragheb**, (2019) and Alasmary *et al.*, (2019) observed carbohydrate had the largest percentage of active ingredients seen, whereas fat had the lowest percentage (2.79), and protein had the highest percentage (5.11) of other constituents.

Table (1): Chemical composition of A. officinarum powder (g/100 g dried).

Nutrients	Crude Protein	Crude Fat	Ash	Carb.	Moisture	Crude Fiber
A. officinarum	5.56	2.23	3.24	59.94	11.76	17.27

Tabulated data in table (2) presented the mean value of TPC, TFC and antioxidant (46.51 ± 0.40 mg/GAE100g, 30.97 ± 1.85 mg/QE100g and $3.05\pm0.26\%$), respectively. These results support those of **Elspeiy** *et al.*, (2022); Eid *et al.*, (2022) and Li *et al.*, (2021) reported that *A. officinarum* contains more bioactive substances, including flavonoids, phenolic acids, and alkaloids, as well as flavones like galangin, quercetin, curcumin, and kaempferol, which are believed to have antioxidant effects, an anti-inflammatory, and promote health benefits.

 Table (2): Total phenol, Flavonoid contents and Antioxidant activity of AOAex.

Sample Parameters	Alpinia officinarum
Total phenols* (GAE/g extract)	46.51 ± 0.40
Total flavonoids* (QE/g extract)	30.97±1.85
Antioxidant activity** (DPPH %)	3.05±0.26

* Values are presented as mean SD. GAE: gallic acid equivalent;

QE: quercitin equivalent. ** Expressed as Ascorbic acid equivalent.

Results in table (3) discovered that LPS groups had a significant decrease in IBW, FBW, FI, BWG% and FER when comparison to negative control rats. LPS observes that ALI caused loss of appetites may be brought on by an increase in oxidative stress and pro-inflammatory cytokines. Whereas, oral administration aqueous extract of *A. officinarum* (100, 150 and 200 mg/kg) caused a significant increase in IBW, FBW, FI, BWG% and FER when in comparison to LPS group, may be as a result of AO anti-

inflammatory and antioxidant properties. These results are consistent with **Pirzadeh** *et al.*, (2021) showed that 100 and 300 mg/kg doses of AO extract administration significantly increased animal body weight compared to control groups. Similar, **Heidari** *et al.*, (2021) observed that AO (200 and 500 mg kg⁻¹) significantly raised body weight in contrast to the diabetes control group, due to the antioxidant potential of the compound.

Parameters Groups	IBW (g)	FBW (g)	BWG %	FI (g/day)	FER
Control (-ve)	189.03±1.64 ^a	215.20±1.60 ^a	13.84±1.13 ^a	16.00	0.058±0.05 ^a
LPS	181.82±1.73 ^a	173.19±1.44 ^d	-4.75±1.80 ^e	10.00	-0.031±0.07 ^e
AOAex 100 mg/kg	184.05±1.13 ^a	186.64±2.62 ^c	1.41±1.62 ^d	12.00	0.008 ± 0.06^{d}
AOAex 150 mg/kg	187.65±1.24 ^a	197.76±2.41 ^b	5.39±1.06 ^c	15.00	0.024±0.07 ^c
AOAex 200 mg/kg	188.44±0.60 ^a	202.54±3.54 ^b	7.48±0.56 ^b	14.00	0.036±0.03 ^b

Table (3): Effect of A. officinarum aqueous extract (AOAex) onBWG%, FI and FER for LPS induced acute lung injury.

Initial body weight (IBW), Final body weight (FBW), Body weight gain (BWG %), food intake (FI) and feed efficiency ratio (FER). Results are expressed as mean \pm SE. Values in each column which have different letters are significantly different at (P \leq 0.05).

Results in table (4) observed that the lung W/D ratio was significantly increased in lung weight and total protein by the LPS group compared to negative control group. These results are consistent with **Sadiq and Zalzala**, (2021) and Su *et al.*, (2023) showed that administering LPS to rats results in a significant rise in the wet/dry ratio when comparison to the negative control group. Conversely, oral aqueous extract of AO (100, 150, and 200 mg/kg) dramatically reduces lung edema in LPS-induced ALI and causes a considerable drop in lung weight when comparison to the positive control group, due to its anti-inflammatory and antioxidant effects. It does not show any statistical significance among both groups of AO at doses

(150 and 200 mg/ kg). Furthermore, the amount of BALF protein concentration rose in the current study with the administration of LPS and then reverted to normal levels with the administration of AO. These findings are in line with **Lee** *et al.*, (2019) and Dikmen *et al.*, (2021) observed that there was a significant increase in total protein of the LPS group-induced ALI compared to the negative control group. One of the signs of pulmonary edoema and inflammation is an increase in the BALF protein concentration brought on by protein extravasation (Müller *et al.*, 2014).

 Table (4): Effect of A. officinarum aqueous extract (AOAex) on lung

 weigh and total protein in BALF for LPS induced acute lung injury.

Parameters Groups	Lung weight (g)	Total Protein (mg/ml)
Control (-ve)	$1.05{\pm}0.07^{d}$	$0.05{\pm}0.04^{\rm e}$
LPS	$2.78{\pm}0.14^{a}$	$0.83{\pm}0.15^{a}$
AOAex 100 mg/kg	1.87±0.13 ^b	0.42 ± 0.10^{b}
AOAex 150 mg/kg	1.61 ± 0.08^{bc}	$0.34{\pm}0.16^{\circ}$
AOAex 200 mg/kg	1.23±0.10 ^{cd}	0.23 ± 0.09^{d}

Results are expressed as mean \pm SE.

Values in each column which have different letters are significantly different at (P \leq 0.05).

The results in table (5) observed that there was a significant reduced ($p \le 0.05$) of hematological parameters (Hb, HCT, RBCs, WBCs) in the group receiving LPS comparison with negative group. LPS are the finest option to cause immune system diseases and the inflammatory process in rats (Li and Zou, 2020).WBCs are an indicator of the health of the immune system and the measurement of high WBC counts in peripheral blood is a common way for determining an infection or inflammation (Kany *et al.*, 2019). The abnormal changes in the blood indices that indirectly affect feed and water intake and weight loss may be the cause of the surge in pro-

Effect of Alpinia officinarum Aqueous Extract on Lipopolysaccharide - Induced Acute Lung Injury

inflammatory cytokines and increased oxidative stress causing fast catabolism and lethargy (Vanitha *et al.*, 2022).

Conversely, the treated groups showed a significant reversal in their values, which, when rats were given an oral dose of an aqueous extract of AOAex along with LPS, haematological measures significantly increased ($p \le 0.05$) in comparison to LPS group. The groups treated with the AOAex seem normal levels in hematological parameters (Hb, HCT, RBCs, WBCs) compared to control negative in a dose dependent manner. The haemoprotective impact of AO may result from increased free radical scavenging activity, antioxidant capabilities, and anti-inflammatory efficiency (Li *et al.*, 2021).

Our findings are supported by **Abbas** *et al.*, (2023) indicated that mice given galangin at a dose of 80 mg kg-1 body weight experienced changes in the median characteristics of haematological measures. Similar, **Elspeiy** *et al.*, (2022) discovered that *Alpinia galanga* administration may improve the blood parameters, immunity, and oxidative condition. **Rajendiran** *et al.*, (2018) observed that rats treated with hexane extract of *A. officinarum* (HEAO) had significantly increased in the levels of haematological markers (Hb, HCT and RBC). This demonstrates that the rats treated with HEAO did not exhibit any symptoms of anemia.

Parameters Groups	Hb (g/dl)	НСТ (%)	RBCs (10 ⁶ /µL)	WBCs (10 ³ /µL)
Control (-ve)	15.98±0.72 ^a	46.25±0.04 ^a	5.46±0.15 ^a	12.47±0.03 ^a
LPS	$8.87{\pm}0.75^{d}$	21.49±0.21 ^d	3.11 ± 0.04^{d}	7.91±0.03 ^d
AOAex 100 mg/kg	11.60±0.68°	36.36±0.14°	4.50±0.57 ^c	9.35±0.06 ^c
AOAex 150 mg/kg	13.18±0.46 ^b	41.50±0.16 ^b	4.89±0.43 ^b	10.76±0.05 ^b
AOAex 200 mg/kg	14.45±0.44 ^a	45.73±0.09 ^a	5.25±0.76 ^a	11.87±0.04 ^a

Table (5): Effect of A. officinarum	aqueous extract (AOAex) on some
hematological parameters in BALF f	or LPS induced acute lung injury.

Hemoglobin (Hb), Hematocrit (HCT), red blood cell (RBC), and white blood cells (WBCs). Results are expressed as mean \pm SE. Values in each column which have different letters are significantly different at (P \leq 0.05).

The findings in table (6) showed that the LPS group had considerably higher neutrophil, lymphocyte, and monocyte counts than the control group. After 4-48 hours after LPS treatment, a crucial indicator of the later stage acute lung inflammation is the progressive concentration of neutrophils and lymphocytes in BALF (**Trivedi** *et al.*, **2020**). The buildup of leukocytes is a major factor in the deterioration of the lungs and worsening of ALI (**Kellner** *et al.*, **2017**). Our findings are consistent with **Sadiq and Zalzala**, (**2021**) observed that a considerable increase in neutrophils and lymphocytes in the LPS model group at a dosage of 50 mg/kg in comparison to healthy group.

Conversely, oral administration of AO (100, 150 and 200 mg/kg) demonstrated a substantial decrease in the serum differential cell percentage of neutrophils, lymphocytes, and monocytes in comparison to LPS group. There was significant difference in serum differential cell percentage (neutrophils and monocytes), with the exception of the lymphocyte findings did not differ among all groups treated with AO. Interestingly, we found that AO extract significantly reduces neutrophil recruitment and activity as measured by an increase in WBC relative to the LPS group. These findings are consistent with **Ni** *et al.*, (2022) demonstrated that treatment with a water-soluble polysaccharide (AOHP) obtained from *A. officinarum* greatly decreased lymphocyte proliferation. Also, **Rajendiran** *et al.*, (2018) observed that hexane extract of *A. officinarum* (HEAO) was successful in lowering lymphocyte, neutrophil levels and raising hematocrit levels, both of which indicated its antioxidant properties.

Parameters	Neutrophils	Lymphocyte	Monocytes			
Groups	%	%	%			
Control (-ve)	$3.94{\pm}0.04^{d}$	$75.82 \pm 0.82^{\circ}$	2.90±0.36 ^e			
LPS	8.80±0.03 ^a	90.66±0.52 ^a	7.83 ± 0.33^{a}			
AOAex 100 mg/kg	5.76 ± 0.07^{b}	84.70±0.93 ^b	5.14±0.21 ^b			
AOAex 150 mg/kg	4.33±0.05 ^c	80.54±1.02 ^b	4.78±0.24 ^c			
AOAex 200 mg/kg	2.87±0.02 ^e	75.24 ± 0.90^{bc}	3.80 ± 0.41^{d}			

 Table (6) Effect of A. officinarum aqueous extract (AOAex) on

 differential cell percentage in BALF for LPS induced acute lung injury.

Results are expressed as mean \pm SE.

Values in each column which have different letters are significantly different at ($P \le 0.05$).

As shown in table (7) the results indicate that there was a significant reduction ($p \le 0.05$) of serum parameters (SOD, CAT, GSH and GPX) but a significant increasing MDA in the group receiving LPS comparison with negative group, this has the potential to compromise lung immunological function. Inflammation and oxidative stress are recognised to play important roles of lung injury (**Kim** *et al.*, **2018**).These outcomes are in line with **Zhang** *et al.*, (**2019**) demonstrated that levels of CAT, SOD, and GSH were found to be inversely connected with LPS-induced acute lung damage, while levels of MDA were found to be positively correlated. Likewise, **Dikmen** *et al.*, (**2021**) found that MDA levels increase while antioxidant activity decrease in LPS-induced ALI. All of these studies confirm and support our results.

On the other hand, the findings of our study indicated that different levels (100, 150, and 200) mg/kg of AOAex provides high protection against oxidative damage, as (SOD, GSH, GPX) levels and CAT activity significantly increased (P \leq 0.05) while MDA significantly reduced (P \leq 0.05) in all the protected groups in comparison to LPS group. The outcomes indicated that oral administration of *A. officinarum* considerably reduced oxidative stress brought on by LPS. It is possible to the conclusion that the antioxidant properties of *A. officinarum*, which contains substances like polyphenols and flavonoids that scavenge reactive oxygen species, are

Research Journal Specific Education - Issue No. 78 - October 2023

responsible for the significant modulation of antioxidant enzymes and oxidative stress. Many studies in this field showed the effectiveness of extracts of this plant against oxidative stress, **Khashan** *et al.*, (2023) suggests that *A. officinarum* extract is helpful in mitigating the negative consequences of elevated oxidative stress, which observed to increase in CAT activity and GSH levels in the protected group. These outcomes are in line with **Elspeiy** *et al.*, (2022) showed that using *A. officinarum* galanga supplements significantly increased CAT, GSH, and SOD levels compared to the control group. Similarly, **Bebars** *et al.*, (2021) demonstrated that *A. officinarum* rhizome extract decreased oxidative stress in the form of increased SOD level and decreased MDA level. Likewise, **Zhao** *et al.*, (2019) found that oxidative stress markers were dramatically reduced while, increased SOD levels after mice were administered with AO extract.

Table (7): Effect of *A. officinarum* aqueous extract (AOAex) on antioxidant enzymes and oxidative stress in lung tissues for LPS induced acute lung injury.

Parameters Groups	MDA (nmol/ml)	SOD (U/L)	CAT (U/L)	GSH (U/L)	GPX (U/L)
Control (-ve)	185.70±3.50 ^d	16.42±0.82 ^a	6.50±0.06 ^a	22.42±1.73 ^a	18.50±0.50 ^a
LPS	310.34±6.30 ^a	8.33 ± 0.52^{d}	3.06±0.05 ^d	12.73±0.95 ^d	9.40±0.30 ^c
AOAex 100 mg/kg	225.81±1.40 ^b	12.42±0.93°	4.52±0.02 ^c	16.72±0.98°	13.96±0.02 ^b
AOAex 150 mg/kg	205.54±1.20 ^c	14.63±1.02 ^b	5.43±0.07 ^b	19.64±1.05 ^b	14.93±0.21 ^b
AOAex 200 mg/kg	$190.32{\pm}0.60^{d}$	15.90±0.90 ^a	6.13±0.02 ^a	21.70±1.28 ^a	17.30 ± 0.12^{a}

Malondialdehyde (MDA), Superoxide dismutase (SOD); Catalase (CAT), Glutathione (GSH) and Glutathione peroxidase (GPx). Results are expressed as mean \pm SE. Values in each column which have different letters are significantly different at (P \leq 0.05).

As shown in table (8) results showed that LPS significantly increased in serum proinflammatory cytokines (IL-1 β , IL-6, IL-10, TNF- α) and IgE in lung tissue comparison with negative control group. These results are consistent with **Sadiq and Zalzala (2021) and Shokry** *et al.*, (2022) found that proinflammatory cytokines increased by LPS treatment. Similar, Lee *et al.*, (2019) observed that LPS stimulates macrophages to

secrete proinflammatory cytokines and activates the inflammatory cascade by increasing the migration and infiltration of immune cells involved in inflammation, and increases in proinflammatory cytokines are thought to play a role in the pathophysiology of ALI and acute respiratory distress syndrome (ARDS).

Conversely, oral of aqueous extract of A. officinarum a doses of (100,150 and 200mg/kg) had a significant reduction in these proinflammatory cytokines and IgE as compared with LPS group, indicating that AO has anti-inflammatory effect against ALI. The findings revealed that the rat group given AO orally once a day at a dose of 200 mg/kg had the lowest level of cytokines and was nearly as healthy as the control group. These findings are in line with Li et al., (2021) observed that A.offcinarum extract (AOE) and its primary bioactive components were found to have anti-inflammatory effects on LPS-induced inflammation. As a result, inhibiting these pro inflammatory chemokines may reduce the inflammatory response, as evidenced by histological investigation. Ni et al., (2022) showed that AOHP significantly improved IL-6. Likewise, Song et al., (2021) observed that oral administration of AOWex dramatically lowered these serum proinflammatory such as TNF- α , because AOWex contains galangin, protocatechuic acid, and epicatechin were discovered to be promising anti-inflammatory compounds. Furthermore, Lin et al., (2020) demonstrated that treatment with total flavonoids derived from the rhizomes of A. officinarum reduced high levels of proinflammatory cytokines (IL-1β, IL-6 and TNF- α) in gastric tissue. Similarly, **Zhao** et al., (2019) observed that IL-6 and TNF- α were down-regulated obviously by A. officinarum extracts could potentially be attributable to its antioxidant action, which was validated in our study.

Regarding the level of IgE, **Jantan** *et al.*, (2023) demonstrated that the effects of *A. officinarum* on the immune system, particularly through inflammation-related signalling pathways. Similarly, **Ni** *et al.*, (2022) found that the mice innate immune state was improved by therapy with a watersoluble polysaccharide derived from *A. officinarum*, and no evident harm was seen. **Song** *et al.*, (2021) observed that the oral of AOWex considerably lowered serum IgE levels, which was validated in our study. Likewise, **Meng** *et al.*, (2018) found that *A.officinarum* administration reversed IgE levels significantly. Likewise, **Lee** *et al.*, (2018) observed that the combination of quercetin and galangin as a main ingredient of AO were more effective in lowering IgE levels.

Table (8): Effect of *A. officinarum* aqueous extract (AOAex) on the proinflammatory cytokines and IgE in lung tissues for LPS induced acute lung injury.

Parameters	IL- 1β	IL-6	IL-10	TNF-α	IgE
Groups	pg/Ml				(ng/ml)
Control (-ve)	13.34 ± 0.70^{e}	20.24 ± 0.94^{e}	11.73 ± 0.12^{d}	70.42 ± 0.80^{e}	170.73 ± 1.6^{e}
LPS	70.42 ± 1.07^{a}	$75.44{\pm}1.60^{a}$	22.31 ± 1.72^{a}	200.23 ± 2.25^{a}	350.02 ±2.3 ^a
AOAex 100 mg/kg	38.50 ± 0.10^{b}	$45.91{\pm}0.50^{b}$	$18.80 \pm 1.70^{\text{b}}$	$145.10{\pm}0.81^{\text{b}}$	258.03 ±3.1 ^b
AOAex 150 mg/kg	$28.22 \pm 0.07^{\circ}$	$35.02 \pm 0.40^{\circ}$	$16.92 \pm 0.11^{\circ}$	$115.51 \pm 0.99^{\circ}$	205.01 ±2.4 ^c
AOAex 200 mg/kg	18.33 ± 0.73^{d}	$25.13{\pm}0.80^{d}$	14.64 ± 3.09^d	$75.21{\pm}0.88^d$	185.04 ± 1.3^{d}

Interleukin-1 (IL-1 β), Interleukin-6 (IL-6), Interleukin-10 (IL-10), Tumor necrotic factor- α (TNF- α) and Immunoglobulin E (IgE). Results are expressed as mean \pm SE. Values in each column which have different letters are significantly different at (P \leq 0.05).

Results of a lung histopathology examination

To establish the preventive efficacy of AO, the lung tissues of rats exposed to LPS-induced ALI were investigated histopathologically. Macroscopic examination of control (ve-) lungs indicated normal histological structure (normal bronchioles and alveoli) (Photo A). On the other hand, the lungs of rats (LPS) group displayed thickening of interstitial septa with inflammatory cells interstitial pneumonia (Photo B). Meanwhile, rats from group 3 had localised interstitial pneumonia (Photo C). However, no histopathological alterations were found in the lungs of rats from group 4 evaluated in other sections (Photos D and D1). On the other hand, group 5 investigated sections revealed no histopathological changes (Photo E).

These results are consistent with **Shokry** *et al.*, (2022) and Su *et al.*, (2023) observed that histopathological examinations in LPS-induced ALI

Effect of Alpinia officinarum Aqueous Extract on Lipopolysaccharide - Induced Acute Lung Injury =

revealed an inflammatory response marked by alveolar epithelial cell desquamation, thickening of the interalveolar septum due to haemorrhage and inflammation, fibroblast development, and excessive leukocyte infiltration.

The current study, on the other hand, found that A.officinarum protected against ALI produced by LPS injection by exerting antioxidant activity and preventing tissue degradation via suppression of inflammatory cytokines and lipid peroxidation. These findings are in line with **Zhao** *et al.*, (2019) observed that pathological sections of lung tissue showed that A. *officinarum* could reduce the infiltration of inflammatory cells, pulmonary edema and pulmonary fibrosis. Similarly, **Dikmen** *et al.*, (2021) showed that plant-derived substances reduced lung tissue damage and demonstrated therapeutic properties.

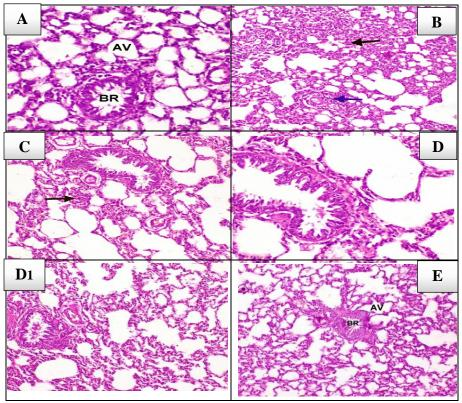

Photo (1): Photomicrograph of rats lung of H&E X 100 and X 200. A= Groups (1)

(ve-) showing the normal histological structure (normal bronchiole (BR) and normal

alveoli (AV). B= group (2) LPS; C= group (3) AOAex 100 mg/kg; D and D1= group

(4) AOAex 150 mg/kg and E= group (5) group AOAex 200 mg/kg.

Conclusion

LPS-induced ALI is protected from by A. *officinarum* aqueous extract (AOAex) through lowering lung inflammatory response suppress the levels of proinflammatory cytokines, reduced neutrophil infiltration and IgE levels, lightened the oxidative stresses, and reduced histopathological changes and tissue damage, due to its anti-inflammatory and anti-oxidant properties. AOAex is a possible option for functional foods to prevent chronic inflammatory illnesses and it may be a promising therapeutic agent in future.

References

- Abbas, Z.S., Sulaiman, G.M., Jabir, M.S., Mohammed, H. A. and Mohammed, S.A. (2023). Antioxidant properties of Galangin with βcyclodextrin: An in vitro and in vivo. *Journal of Applied Sciences and Nanotechnology*, 3(1), 80-89.
- Aebi, H. (1984). Catalase in vitro. *Methods Enzymol.*, 105: 121–126.
- Akbar, S. (2020). *Alpinia galanga* (L.)Willd. (*Zingiberaceae*) In:Handbook of 200 Medicinal Plants. *Springer, Cham*, 207-216.
- Alasmary, F.A., Assirey, E.A., El-Meligy, R.M., Awaad, A. S., El-Sawaf, L.A., Allah, M.M. and Alqasoumi, S.I. (2019). Analysis of *Alpina* officinarum Hance, chemically and *biologically*. Saudi Pharmaceutical Journal, 27(8), 1107-1112.
- AOAC (2010). Official Methods of Analysis, 18th ed.; Association of Official Analytical Chemists: Washington, DC, USA.

Effect of Alpinia officinarum Aqueous Extract on Lipopolysaccharide - Induced Acute Lung Injury =

- Bain, B.J., Bates, I., Laffan, M.A. and Lewis, S.M. (2016). Dacie and Lewis practical haematology: expert consult: online and print. *Elsevier Health Sciences*. The 12th Edition, 214-227.
- Bebars, N., El Habeby, M., Issa, N. and El-Dien, N. (2021). Effect of *Alpinia officinarum* rhizome extract on fertility and sexual behavior of adult male albino rats treated with sotalol. *The Egyptian Journal of Hospital Medicine*, 84(1), 2285-2296.
- Cen, M., Ouyang, W., Zhang, W., Yang, L., Lin, X., Dai, M., Hu, H., Tang, H., Liu, H., Xia, J. and Xu, F. (2021). MitoQ protects against hyperpermeability of endothelium barrier in acute lung injury via a Nrf2dependent mechanism. *Redox biology*, *41*, 101936.
- Champman, D.; Castilla, R. and Compel, J. (1959). Evaluation of protein in foods. I-A: method for determination of protein efficiency ratio, Can. *Journal Biochem Physiol.*, 37: 679 686.
- Chatatikun, M. and Chiabchalard, A. (2013). Phytochemical screening and free radical scavenging activities of orange baby carrot and carrot (*Daucus carota* Linn.) root crude extracts. *Journal Chem. Pharmaceut*. Res. 5 (4), 97–102.
- Dikmen, N., Cellat, M., Etyemez, M., İşler, C.T., Uyar, A., Aydın, T. and Güvenc. М. (2021).Ameliorative effects of oleuropein on lipopolysaccharide-induced lung injury model acute in rats. Inflammation, 44(6), 2246-2259.
- Draper, H. and Hadley, M. (1990). Malondialdehyde determination as index of lipid per-oxidation. *Methods Enzymol*, 186: 421-431.
- Eid, M., Mostafa, M., Shalabi, O., Ismail, M. and El Metwally, R. (2022). Effect of adding *Alpinia* officinarum powder on the properties and shelf life of white soft cheese made from goat's milk. *Journal of Food and Dairy Sciences*, 13(12), 211-216.
- El-shiekh, R.A., Al-Mahdy, D., Hifnawy, M.S. and Abdel Sattar, E.A., (2019). In-vitro screening of selected traditional medicinal plants for their anti-obesity and anti-oxidant activities. *South Afr. Journal* Bot. 123, 43–50.

- Elspeiy, M., Abdella, M., El-Kamhawy, A. and Abd-Elaal, M. (2022). Impact of *Alpinia officinarum* and zinc on: 1- some blood parameters, immunity and antioxidant status in californian rabbit bucks. *Egyptian Journal of Rabbit Science*, 32(1), 1-17.
- Fischbach, F.T. (2015). Chapter 2: Blood Studies: Hematology and Coagulation. In M. B. Dunning, ed., *A manual of Laboratory and Diagnostic tests* (9th ed, pp. 53–177). Wolters Kluwer Health, Lippincott Williams & Wilkins.
- Gabarin, R. S., Li, M., Zimmel, P. A., Marshall, J. C., Li, Y. and Zhang, H. (2021). Intracellular and extracellular lipopolysaccharide signaling in sepsis: Avenues for novel Therapeutic Strategies. *Journal of innate immunity*, 13(6), 323–332.
- Habig, W.H., Pabst, M.J. and Jacoby, W.B. (1974). Glutathione Stransferases: the first enzymatic step in mercapturic acid formation. Journal Biological *Chemictery*, 249:7130-7139.
- Heidari, H., Abdollahi, M., Khani, S., Nojavan, F., and Khani, S. (2021). Effect of *Alpinia officinarum* extract on reproductive damages in streptozotocin induced diabetic male rats. *Journal of Diabetes & Metabolic Disorders*, 20, 77-85.
- Jantan, I., Haque, M.A., Rohani, A.S., Nugraha, S.E., Salim, E., Septama, A.W. and Ibrahim, S. (2023). Immunomodulatory effects and mechanisms of the extracts and secondary compounds of Zingiber and Alpinia species: A review. *Frontiers in pharmacology*, 14,1222195.
- Kany, S., Vollrath, J.T., and Relja, B. (2019). Cytokines in Inflammatory Disease. *International Journal of Molecular Sciences*, 20(23), 6008.
- Karki, R., Sharma, B. R., Tuladhar, S., Williams, E. P., Zalduondo, L., Samir, P., Zheng, M., Sundaram, B., Banoth, B., Malireddi, R. K. S., Schreiner, P., Neale, G., Vogel, P., Webby, R., Jonsson, C. B. and Kanneganti, T. D. (2021). Synergism of TNF-α and IFN-γ triggers inflammatory cell death, tissue damage, and mortality in SARS-CoV-2 infection and cytokine shock syndromes. *Cell*, 184(1), 149–168.e17.

= Effect of Alpinia officinarum Aqueous Extract on Lipopolysaccharide - Induced Acute Lung Injury =

- Kellner, M., Noonepalle, S., Lu, Q., Srivastava, A., Zemskov, E. and Black, S.M. (2017). ROS Signaling in the Pathogenesis of Acute Lung Injury (ALI) and Acute Respiratory Distress Syndrome (ARDS). *Advances in experimental medicine and biology*, *967*, 105–137.
- Khashan, M.H., Jawad, R.A. and Hamza, N.M. (2023). Evaluation of the protective action of officinarum extract against bisphenol A-induced oxidative stress and DNA damage in male albino rats. *Journal of Survey in Fisheries Sciences*, *10*(3S), 4805-4814.
- Kim, K., Shim, D., Lee, J.S., Zaitsev, K., Williams, J.W., Kim, K.W., Jang, M.Y., Jang, H.S., Yun, T.J., Lee, S.H., Yoon, W.K., Prat, A., Seidah, N.G., Choi, J., Lee, S.P., Yoon, S.H., Nam, J.W., Seong, J.K., Oh, G.T., Randolph, G.J., Artyomov, M.N., Cheong, C. and Choi, J.H., (2018). Transcriptome analysis reveals non foamy rather than foamy plaque macrophages are proinflammatory in atherosclerotic murine models. *Circ. Res.* 123 (10), 1127–1142.
- Kim, T.E., Park, S.W., Cho, N.Y., Choi, S.Y., Yong, T.S., Nahm, B.H., Lee, S. and Noh, G. (2002). Quantitative measurement of serum allergenspecific IgE on protein chip. *Experimental & molecular medicine*, 34(2), 152 158.
- Lee, H.N., Shin, S.A., Choo, G.S., Kim, H.J., Park, Y.S., Kim, B.S. and Jung, J.Y. (2018). Anti-inflammatory effect of quercetin and galangin in LPS-stimulated RAW264. 7 macrophages and DNCB-induced atopic dermatitis animal models. *International Journal of Molecular Medicine*, 41(2), 888-898.
- Lee, S.A., Lee S.H., Kim, J.Y. and Lee, W.S. (2019). Effects of glycyrrhizin on lipopolysaccharide-induced acute lung injury in a mouse model, *J. Thorac. Dis.*, 11:1287-1302.
- Li, C.Y., Cheng, S.E., Wang, S.H., Wu, J.Y., Hsieh, C.W., Tsou, H.K. and Tsai, M.S. (2021). The anti-inflammatory effects of the bioactive compounds isolated from *Alpinia officinarum* Hance mediated by the suppression of NF-kappaB and MAPK signaling. *The Chinese journal of physiology*, *64*(1), 32–42.

- Li, T., and Zou, C. (2020). The role of deubiquitinating enzymes in acute lung injury and acute respiratory distress syndrome. *Int. Journal. Mol. Sci*,21:1-20.
- Lim, T.K. (2016). *Zingiber officinale*. Edible Medicinal and Non-Medicinal Plants: Volume 12 *Modified Stems, Roots, Bulbs*, 469-560.
- Lin, K., Wang, Y., Gong, J., Tan, Y., Deng, T. and Wei, N. (2020). Protective effects of total flavonoids from *Alpinia officinarum* rhizoma against ethanol-induced gastric ulcer in vivo and in vitro. *Pharmaceutical Biology*, 58(1), 854-862.
- Meng, L., Li, L., Lu, S., Li, K., Su, Z., Wang, Y., Fan, X., Li, X. and Zhao, G. (2018). The protective effect of dexmedetomidine on LPS-induced acute lung injury through the HMGB1-mediated TLR4/NF-κB and PI3K/Akt/mTOR pathways. *Mol. Immunol.*;94: 7 17.
- Mensor, L.L., Menezes, F.S., Leitão, G.G., Reis, A.S., dos Santos, T.C., Coube, C.S. and Leitão, S.G. (2001). Screening of Brazilian plant extracts for antioxidant activity by the use of DPPH free radical method. Phytotherapy research: PTR, 15(2), 127–130.
- Moin, V.M. (1986). A simple and specific method for determining glutathione peroxidase activity in erythrocytes. *Laboratornoe Delo*, 12 (12): 7247. PMIDÂ 2434712.
- Müller-Redetzky, H.C., Suttorp, N., and Witzenrath, M. (2014). Dynamics of pulmonary endothelial barrier function in acute inflammation: mechanisms and therapeutic perspectives. *Cell and tissue research*, 355, 657-673.
- Nagaraju, M., Kalahasti, K.K., Reddy, K.P., Addi, U.R., Satyavani, M., Reddy, G.B., and Reddy, S.S. (2022). Immunomodulatory effect of turmeric, amla, and pepper mixture against sepsis-induced acute lung injury in rats. *Journal of Food Science and Technology*, 60 (1), 252–261.
- Negm, S. H., and Ragheb, E. M. (2019). Effect of (*Alpinia officinarum*) hance on sex hormones and certain biochemical parameters of adult male

Effect of Alpinia officinarum Aqueous Extract on Lipopolysaccharide - Induced Acute Lung Injury =

experimental rats. J. of Food and Dairy Sci., Mansoura Univ., 10 (9):315-322.

- Ni, J., Chen, H., Zhang, C., Luo, Q., Qin, Y., Yang, Y. and Chen, Y. (2022). Characterization of *Alpinia officinarum* Hance polysaccharide and its immune modulatory activity in mice. *Food & Function*, *13*(4), 2228-2237.
- Pirzadeh, M., Barary, M., Hosseini, S.M., Kazemi, S. and Moghadamnia, A.A. (2021). Ameliorative effect of *Alpinia officinarum* Hance extract on nonylphenol -induced reproductive toxicity in male rats. *Andrologia*, 53(6), e14063.
- Rajendiran, V., Natarajan, V. and Devaraj, S. N. (2018). Antiinflammatory activity of *Alpinia officinarum* hance on rat colon inflammation and tissue damage in DSS induced acute and chronic colitis models. *Food Science and Human Wellness*, 7(4), 273-281.
- Redinbaugh, M.G. and Turley, R.B. (1986). Adaptation of the bicinchoninic acid protein assay for use with microtiter plates and sucrose gradient fractions. *Analytical biochemistry*, 153(2), 267–271.
- Reeves, P.G., Nielsen, F.H. and Fahey, G.C. (1993). AIN-93 purified diets for laboratory rodents: Final report of the American Institute of Nutrition ad hoc writing committee on the reformulation of the AIN-76A rodent diet. *The Journal of Nutrition*, 123(11), 1939–1951.
- Saadat, S., Beheshti, F., Askari, V.R., Hosseini, M., Mohamadian Roshan, N. and Boskabady, M.H.(2019). Aminoguanidine affects systemic and lung inflammation induced by lipopolysaccharide in rats. *Respiratory research*, 20, 1-13.
- Saboo, S.; Chavan, R.; Tapadiya, G. and Khadabadi, S. (2014). An organized assessment of species of plants of *Alpinia* Genera, belonging to Family "*Zingiberaceae*". *American Journal of Ethnomedicine*, 1(2): 102-108.

- Sadiq, A.T., and Zalzala, M.H. (2021). The possible protective effect of safranal on the lipopolysaccharide-induced acute lung injury in Mice. *International Journal of Drug Delivery Technology*,11(3):771-776.
- Shokry, A.A., El-Shiekh, R.A., Kamel, G., Bakr, A.F. and Ramadan, A. (2022). Bioactive phenolics fraction of *Hedera helix* L. (Common Ivy Leaf) standardized extract ameliorates LPS-induced acute lung injury in the mouse model through the inhibition of proinflammatory cytokines and oxidative stress. *Heliyon*, 8(5), e09477.
- Singh, R., Singh, N., Saini, B. S. and Rao, H.S. (2008). In vitro antioxidant activity of pet ether extract of black pepper. *Indian Journal of Pharmacology*, 40(4), 147-151.
- Snedecor, G.W and Cochron, W.G. (1989). Statistical Methods. 8th edi, USA, Lowa. State Univ. Press, Ames, Lowa.
- Song, H.K., Park, S.H., Kim, H.J., Jang, S. and Kim, T. (2021). *Alpinia officinarum* water extract inhibits the atopic dermatitis-like responses in NC/Nga mice by regulation of inflammatory chemokine production. *Biomedicine & Pharmacotherapy = Biomedecine & Pharmacotherapie*, 144, 112322.
- Spitz, D.R and Oberley, L.W. (1989). An assay for superoxide dismutase activity in mammalian tissue homogenates. *Anal Biochem*; 179:8-18.
- Su, M., Qi, H., Huang, Q., Wang, L., Guo, X., and Wang, Q.(2023). Acute arsenic exposure exacerbates lipopolysaccharide-induced lung injury possibly by compromising the integrity of the lung epithelial barrier in rats. *The Science of the Total Environment*, 857(Pt 2), 159561.
- Trivedi, J., Shaikh, J., Chavan, N., Thorve, D., Chaudhary, B., Karade, A., Gupta, S., Patel, A. and Bhagwat, S. (2020). Pretreatment of nafthromycin attenuates inflammatory response in murine lipopolysaccharide induced acute lung injury. *Cytokine*, 129:155049.
- Vanitha Sree, K., Usha Rani, M., Gopala Reddy, A., Lakshman, M. and Kalyani, P. (2022). Therapeutic efficacy of galangin and piperine individually and in combination with the bleomycin on body weights and

= Effect of Alpinia officinarum Aqueous Extract on Lipopolysaccharide - Induced Acute Lung Injury =

hematology alterations in c57bl/6 mice. *The Pharma Innovation Journal*, 11(9S): 3253-3256.

- Yoo, G., Park, J.H. and Kim, S.H. (2021). Neuraminidase inhibitory diarylheptanoids from *Alpinia officinarum*: In vitro and molecular docking studies. *Bioorg Chem*, 107:104526.
- Zhang, H., Sha, J., Feng, X., Hu, X., Chen, Y., Li, B. and Fan, H. (2019). Dexmedetomidine ameliorates LPS induced acute lung injury via GSK-3β/STAT3-NF-κB signaling pathway in rats. *International immunopharmacology*, *74*, 105717.
- Zhao, Y.X., Ruan, W.J., Xue, W.L. and Zhao, L. (2019). *Alpinia* officinarum Hance extract alleviates particulate matter-induced lung injury in mice. *Asian Pac J Trop Med*, 12(12): 565-573.

تأثير مستخلص الخولنجان المائى على اصابة الرئة الحادة الناتجة عن عديد السكاريد الدهنى فى الفئران شيماء حسن نجم* ، هانى جابر المصرى** ، الاء أسامة أبو راية**

اللخص العربى:

كان الهدف من هذه الدراسة هو تقييم تأثير مستخلص الخولنجان المائي على اصابة الرئة. الحادة الناتجة عن الحقن بمادة عديد السكاريد الدهني. تم تقسيم خمسين من ذكورالفئران البالغة من سلالة الألبينو وزنها (١٨٠±١٠جم) بشكل عشوائي إلى مجموعتين رئيسيتين:المجموعة الرئيسية الأولى وعددها ٩ فئران تلقت النظام الغذائي الأساسي كمجموعة ضابطة سالبة. والمجموعة الرئيسية الثانية وعددها ٤١ فأر وتم حقن فئران هذه المجموعة بعديد السكاريد الدهني بجرعة ٥٠ ملجم / كجم من وزن الجسم لاحداث اصابة الرئة ، وبعد ذلك تم تشريح ٥ فئران للتأكد من اصابة الرئة. ثم تم إعادة تقسيم الفئران المصابة إلى ٤ مجموعات متساوية (٩ فئران لكل منها) على النحو التالى: حيث اعتبرت مجموعة واحدة منهم كمجموعة ضابطة موجبة و"مجموعات تم تغذيتهم على نظام غذائي اساسي مع جرعات فموية من مستخلص الخولنجان المائي بجرعات (١٠٠، ١٥٠، ٢٠٠) ملجم / كجم على التوالي لمدة ٢٨ يوم . اشارت النتائج الي أن المجموعات التي تلقت مستخلص الخولنجان المائي انخفضت فيهم مستويات السيتوكينات المؤيدة للالتهابات (IL-1β, neutrophil والإجهاد التأكسدي. وايضا انخفض تسلل الخلايا (IL-6, IL-10, TNF-α lymphocytes, monocytes ومستوى IgE. في المقابل تم تحسين القياسات الدموية (Hb, (SOD, CAT, GSH and GPX) والإنزيمات المضادة للأكسدة HCT, RBCs, WBCs) بشكل كبير في الدم ، انسجة الربَّة وسائل غسيل القصبات الهوائية. بالإضافة إلى ذلك كانت هناك تحسينات كبيرة في الفحص الهستوياثولوجي لانسجة الرئة المصابة بعديد السكاريد الدهني. يمكن التوصية بأن استهلاك المستخلص المائي للخولنجان له تأثيرات مضادة للأكسدة ومضادة للالتهابات والتي تلعب دورًا أكثر أمانًا في علاج إصابة الرئة الحادة وتمنع الالتهابات والمضاعفات في الفئران.

الكلمات المفتاحية : الخولنجان ، متلازمة الضائقة التنفسية الحادة ، التليف الرئوى ، السيتوكينات المسببة للالتهابات ، عديد السكاريد الدهنى ، الاجهاد التأكسدى ، فئران.

قسم الاقتصاد المنزلي- كلية التربية النوعية - جامعة بورسعيد

قسم التغذية وعلوم الأطعمة - كلية الإقتصاد المنزلى - جامعة حلوان